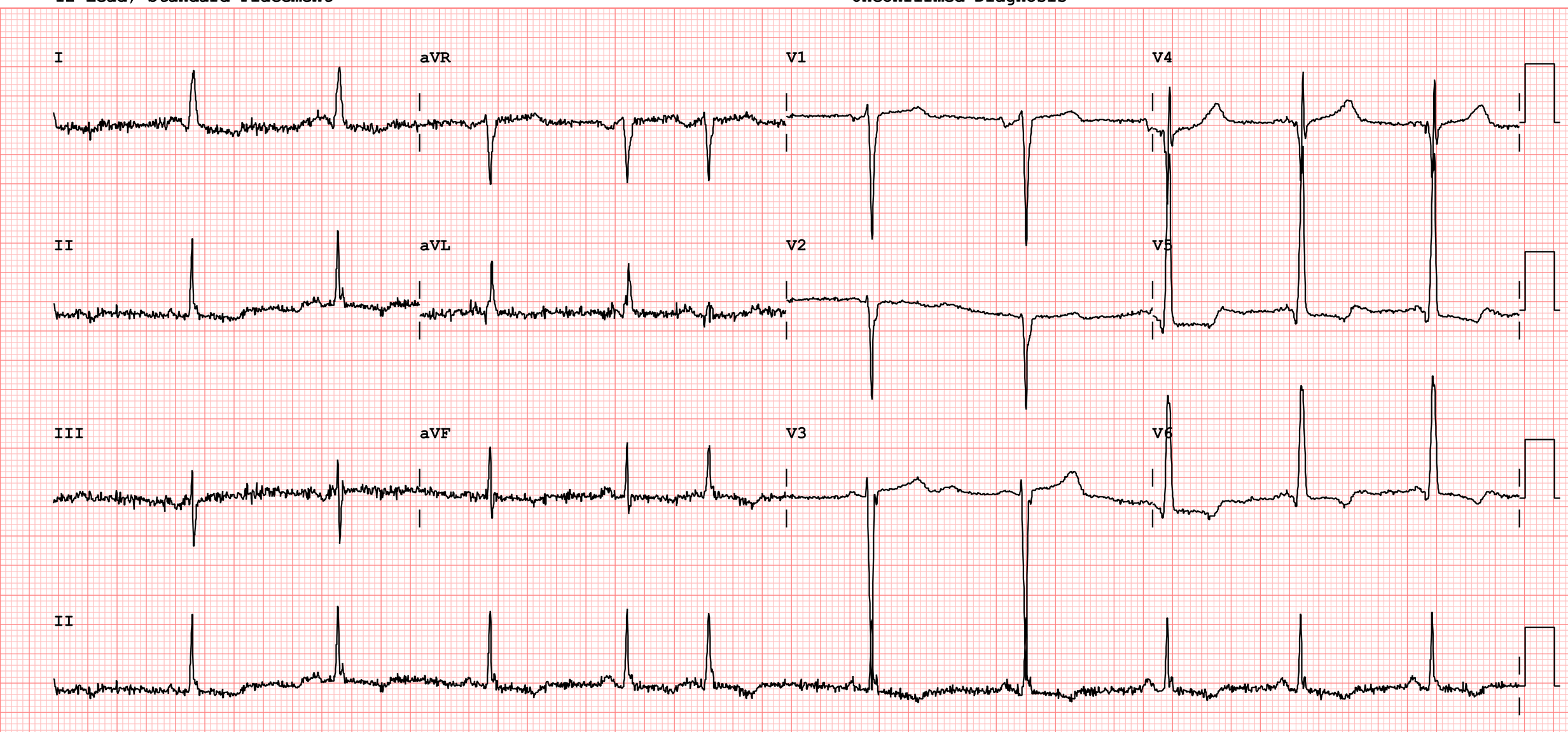
GUDLA NAMBESHAM 21/09/2020 12:56:48

70 Years Male SRINIVASA HEART CENTRE,HNK,WGL.

Rate	62	. SINUS RHYTHM	normal P axis, V-rate 50- 99
RR	968	. ATRIAL PREMATURE COMPLEX	SV complex w/ short R-R interval
PR	136	. LVH WITH SECONDARY REPOLARIZATION ABNORMALITY	multi-LVH criteria, abnrm ST-T
QRSD	105		
QT	464		
QTcB	472		
QTcF	469		
--AXIS--			
P	38		
QRS	15		
T	252		

- ABNORMAL ECG -

12 Lead; Standard Placement Unconfirmed Diagnosis



Device: Speed: 25 mm/sec Limb: 10 mm/mV Chest: 10.0 mm/mV F 60~ 0.15-150 Hz 100B CL P?